

Before



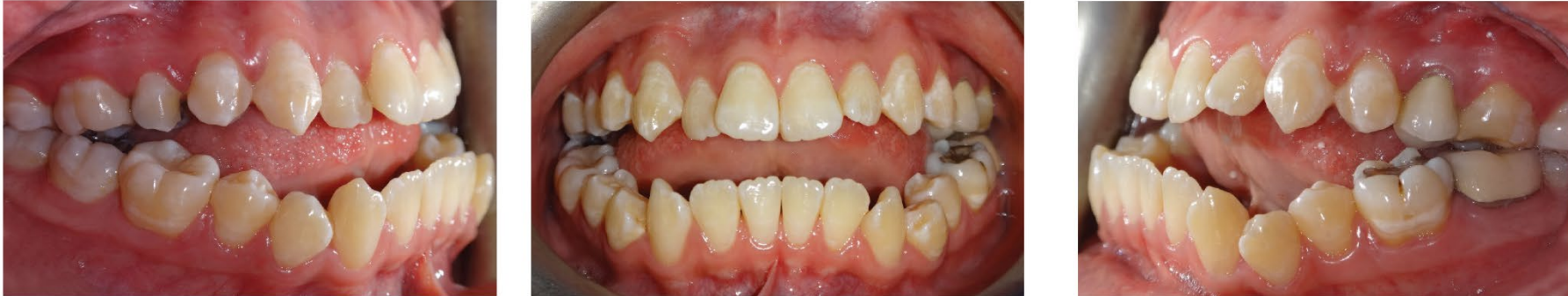

After



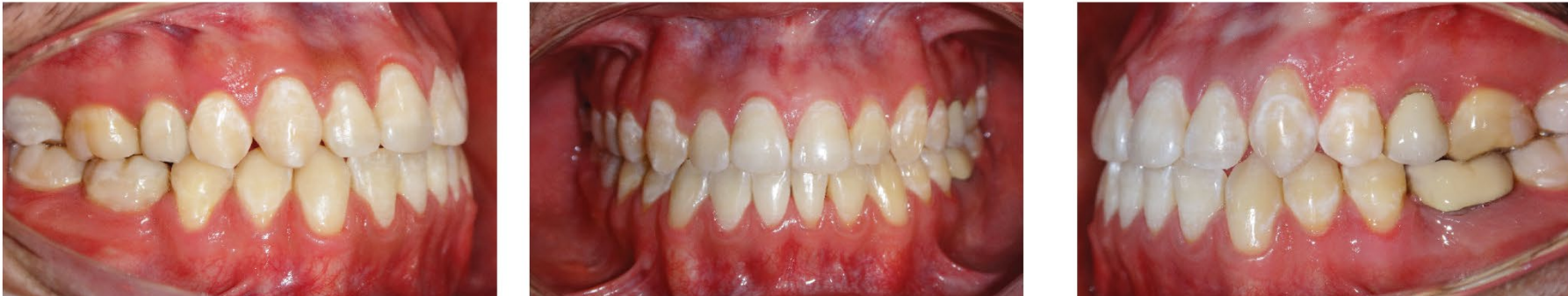

Figure 3: Intrusion of maxillary posterior teeth using the I-plate. In this adult patient with a severe open bite and Class III skeletal relation, significant intrusion of maxillary posterior teeth was achieved using I-Plates after maxillary expansion.