

Before



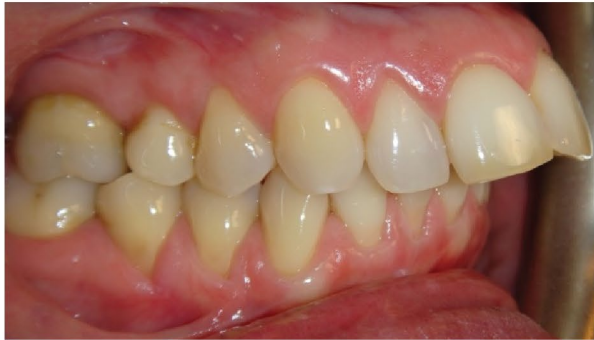

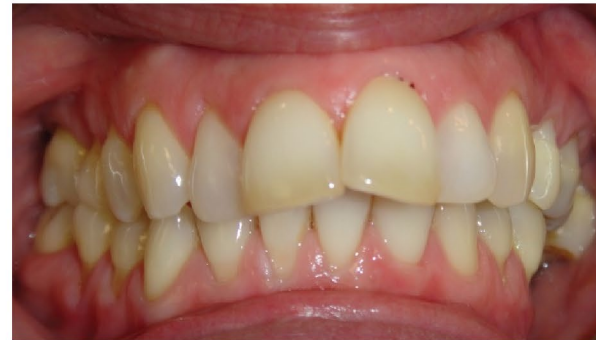

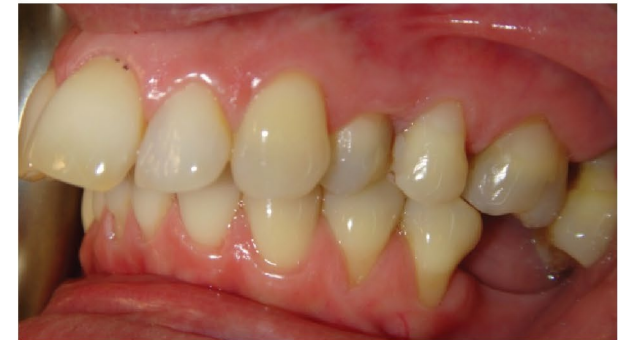

After



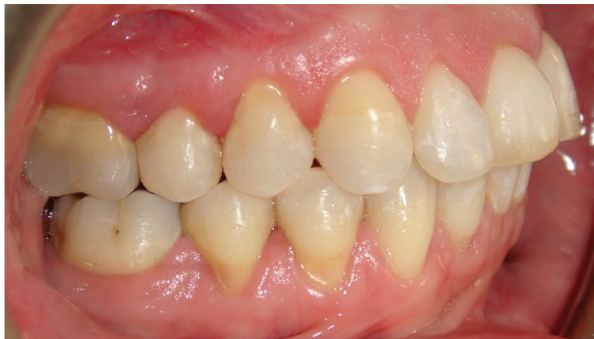

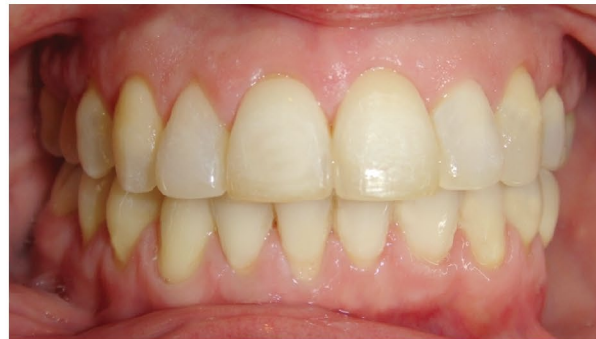

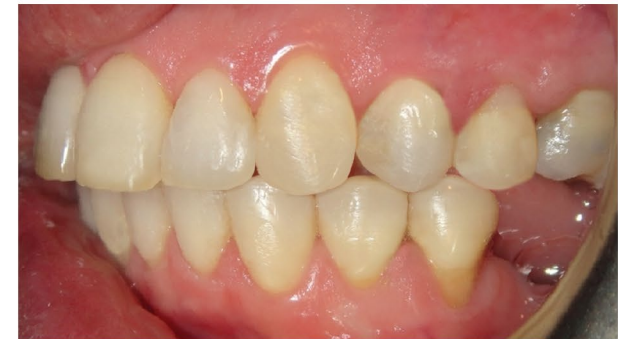

Figure 7. Bilateral maxillary posterior tooth distalization to address dental Class II malocclusion. In this patient a D-plate was used to achieve bilateral distalization of maxillary posterior teeth, followed with retraction of the anterior teeth.