## **INV**VATION

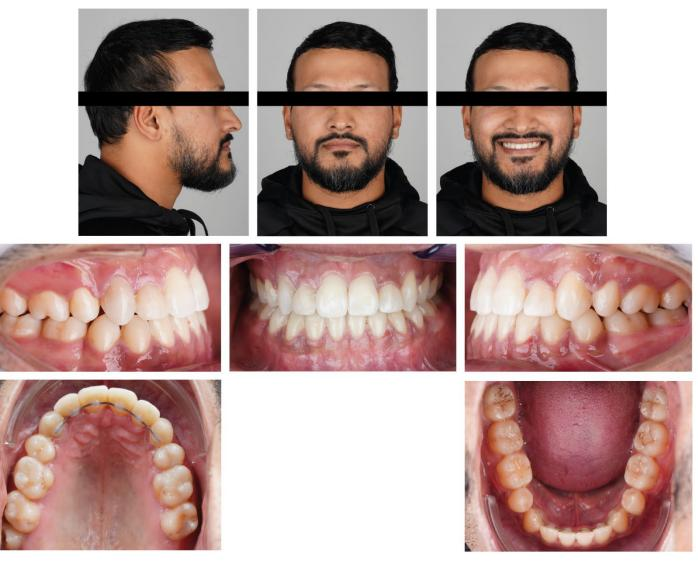

**Figure 5:** Post-treatment and intra-oral photographs. Post-treatment facial portrait demonstrate an improvement in the facial profile, with an increase in the lower facial height, and improved smile esthetics. Intra-oral photographs show maxillary arch development, aligned maxillary and mandibular dentition, full correction of the crossbite, an ideal overjet and overbite relation, Class I molar and canine occlusal relationship, correction of the incisal/occlusal plane cant and closure of the extraction spaces. Both maxillary and mandibular dental midlines are aligned with the facial midline. Gingival margins and heights of contour improved around the anterior teeth. Lingual fixed retainers are shown extending from canine to canine in both arches.

Abdullah F, Sangsuwon C, Alansari S, Alikhani M, Giovanetti M, Nervina JM, Teixeira CC, Alikhani M. Improvement of nasal septal deviation in response to Orthodontic treatment in an adult patient. December 2022. 1(1)e4. doi:10.30771/2022.4