

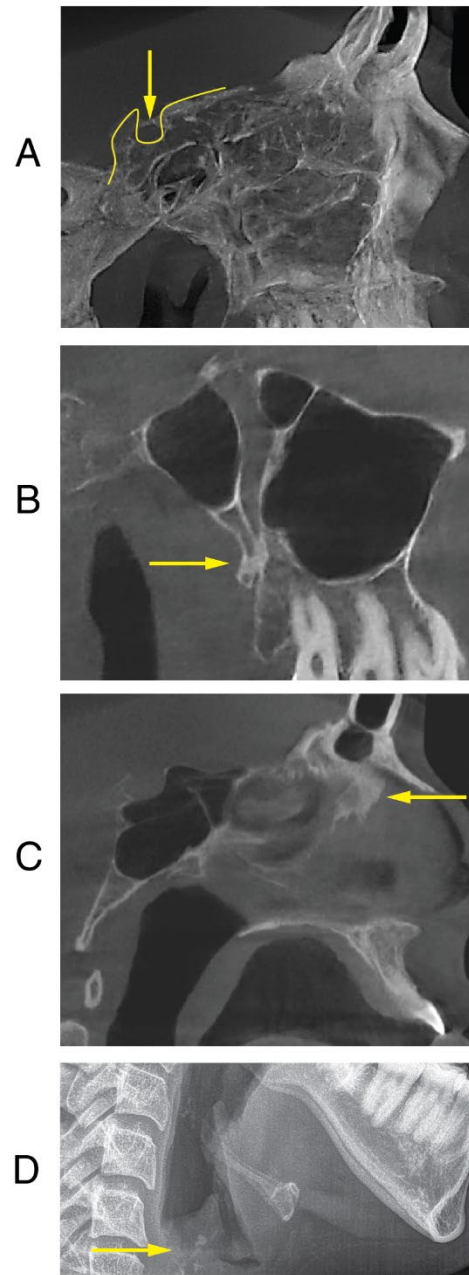


Figure 9: Sporadic Ossification in NM patients. Radiographic images show sporadic ossification in the form of a bridge in the sella turcica (A), fusion of the pterygoid process of the sphenoid bone to the posterior wall of the maxilla in the pterygomaxillary fissure (B), nasal septum (C), and neck in the area of the epiglottis (D).